


Adrian P. Jackson, MD  
Cervical Spine Specialist  
Premier Spine Care  
[www.premierspinecare.com](http://www.premierspinecare.com)



## Cervical Spine Injuries in The Work Comp Population

---

---

---

---

---

---

---

---

## Outline

- Basics
  - Definitions
  - Anatomy of Cervical Spine
  - Diagnosis
  - Treatment
  - How to Efficiently Plan for Treatment

Adrian P. Jackson, MD  
Cervical Spine Specialist

---

---

---

---

---

---

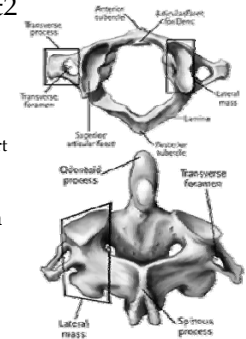
---

---

## Cervical Bone Anatomy

### Upper C-Spine, C1&2

- **C1- Superior View Shown**
  - Called the "Atlas"
  - No Vertebral Body
  - Wide Lateral Masses Support the Skull
  - Majority of Flex/Ext
- **C2- Posterior View Shown**
  - Called the "Axis"
  - Odontoid Process (Dens) is Pivot Point for the Atlas
  - Majority of Rotation



Adrian P. Jackson, MD  
Cervical Spine Specialist

---

---

---

---

---

---

---

---

## Cervical Bone Anatomy

### Sub-Axial (Lower) Cervical Spine C3-7

- **C3-7 have Similar Features:**
  - Lateral Masses with Facets
  - Large Vertebral Foramina
  - Uncinate Processes form Uncovertebral Joints (Joints of Luschka)
  - Vertebral Artery Foramen
- **Key Anatomical Landmarks:**
  - Carotid tubercle – C6
  - Vertebral Prominens – C7



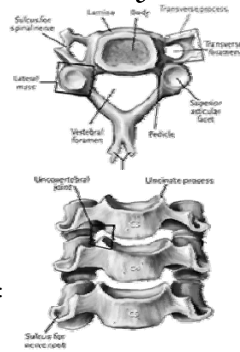

Adrian P. Jackson, MD  
Cervical Spine Specialist

---

---

---

---

---

---

---

---

## Cervical Arteries

- **Vertebral arteries (2)**
  - Transverse Foramen C6-C1
  - Enter Through Foramen Magnum
- **Carotid arteries (2)**
  - Anterolateral to Vertebral Bodies
  - Enter Through Foramen Lacerum



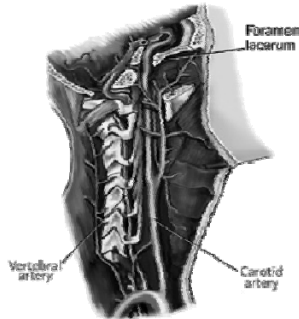

Adrian P. Jackson, MD  
Cervical Spine Specialist

---

---

---

---

---

---

---

---

## Cervical Conditions Based On Symptoms & Anatomy

- **Axial/Mechanical Causes → Neck Pain**
  - Problems with Bone, Facet Joints, Discs, Ligaments, and/or Muscles
  - Causes: Muscle Strain, Degeneration, Instability, Fracture
  - Generally called Myofascial Pain
- **Nerve Root → Pain, Numbness, Weakness**
  - Causes: Disc Herniation, Spinal Stenosis = Radiculopathy
- **Spinal Cord → Gait, Coordination, Bowel/Bladder**
  - Compression/ Dysfunction of Spinal Cord (CNS)
  - Causes: Spinal Stenosis, Ligament Ossification = Myelopathy

Adrian P. Jackson, MD  
Cervical Spine Specialist

---

---

---

---

---

---

---

---

### *Initial Evaluation*

- ❑ Diagnosis (is it Actually a Cervical Spine Problem?)
- ❑ Causation
- ❑ Examination
- ❑ Treatment Plan
- ❑ Patient Education

Adrian P. Jackson, MD  
Cervical Spine Specialist

---

---

---

---

---

---

---

### *Work Injury?*



- ❑ Symptoms May Develop Suddenly with or without a Major Traumatic Event
- ❑ Usually Complain of a Combination of Pain/Numbness/Tingling in a Dermatomal Distribution
- ❑ Most Legitimate Patients will have Radiographic Degenerative Changes with a Symptom Inciting Event (the **Prevailing Factor**)

Adrian P. Jackson, MD  
Cervical Spine Specialist

---

---

---

---

---

---

---

### *Injury?*

- ❑ Need to Correlate Radiographic Findings with Clinical Complaints
- ❑ Do the Complaints Match the Injury and the Radiographic Findings?
- ❑ Most Work-Related Injuries will be Caused by Disc Pathology or the Development of Radiculopathy from Underlying Degeneration

Adrian P. Jackson, MD  
Cervical Spine Specialist

---

---

---

---

---

---

---

## Everybody has “Arthritis”

- (Boden et. al., *JBJS*, 1990) **MRI in 63 Asymptomatic Volunteers:**
- 19% Younger than 40 and 28% Older than 40 Showed Bulging Discs, HNP, or Foraminal Stenosis
- 25% Younger than 40 and 56% Older than 40 Showed Degenerative Discs (Decreased Signal on T2 Images)

Adrian P. Jackson, MD  
Cervical Spine Specialist

---

---

---

---

---

---

---

---

## 52 y.o. Carpenter: C6/7 Disc Herniation: Where is His Pain?



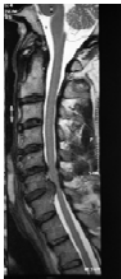

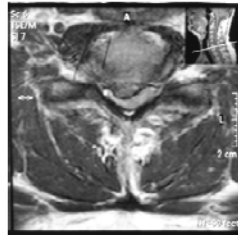

Adrian P. Jackson, MD  
Cervical Spine Specialist

---

---

---

---

---

---

---

---

## Minimal Radicular Pain. The Pain was from a Rotator Cuff Tear!!



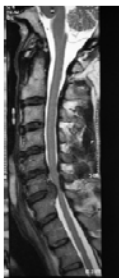

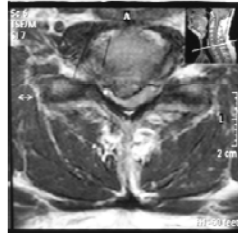

Adrian P. Jackson, MD  
Cervical Spine Specialist

---

---

---

---

---

---

---

---

## *The Golden Rule*



***TREAT THE PATIENT,  
NOT THE PICTURE***

Adrian P. Jackson, MD  
Cervical Spine Specialist

---

---

---

---

---

---

---

## *Physical Examination*

- ☐ Standing
  - ☐ Gait/Balance
  - ☐ Palpation of Paraspinal Muscles/Medial Scapular Borders
  - ☐ Forward Flexion/Hyperextension of Low Back

Adrian P. Jackson, MD  
Cervical Spine Specialist

---

---

---

---

---

---

---

## *Physical Examination*

- ☐ Seated
  - ☐ ROM: Flex/Ext/Rotation/Side Bending
  - ☐ Spurling's Sign
  - ☐ Muscle Strength:  
Deltoid/Biceps/Triceps/Wrist Flexors & Extensors/Intrinsics
  - ☐ Shoulder Exam!
  - ☐ Peripheral Nerve Exam (Wrist/Elbows)

Adrian P. Jackson, MD  
Cervical Spine Specialist

---

---

---

---

---

---

---

## *Physical Examination*

- Seated
  - Sensation: Light Touch and Pin Prick
  - Reflexes: Biceps/Triceps/Brachioradialis /Knees/ Ankles
  - Hoffman' s Sign
  - Clonus
  - Babinski Reflex

Adrian P. Jackson, MD  
Cervical Spine Specialist

---

---

---

---

---

---

---

## *Imaging Modalities*

- Plain X-Rays, including Flexion/Extension, especially for Trauma
- MRI – Sensitive Modality for Cervical Soft Tissue Elements (Discs, etc). Often used as Initial Imaging Study for Cervical Radiculopathy. My Personal Imaging Study of Choice. Non-Invasive
- CT Myelography – Helpful for Bony Compression. Invasive. Usually Unnecessary unless MRI is Contraindicated

Adrian P. Jackson, MD  
Cervical Spine Specialist

---

---

---

---

---

---

---

## *Cervical Conditions– Most Common*

- Herniated Discs & Radiculopathy
- Mild Trauma - Neck Strain- “Whiplash”
- Disc Degeneration, Stenosis, Radiculopathy & Myelopathy
- Severe Trauma- Fractures & Dislocations, Possible Nerve Root & Spinal Cord Trauma

Adrian P. Jackson, MD  
Cervical Spine Specialist

---

---

---

---

---

---

---

## *Cervical Radiculopathy*

- ❑ Radiculopathy: Symptoms Caused by Compression of a Specific Nerve Root
- ❑ This is the Most Common Type of Cervical Spine Issue in the Work Comp Patient (other than a minor strain)

Adrian P. Jackson, MD  
Cervical Spine Specialist

---

---

---

---

---

---

---

## *Radiculopathy*

- ❑ A Clinical Diagnosis
- ❑ 4% of Population is on Long-Term Disability for Neck Pain/Radiculopathy
- ❑ Represents Compression of an Exiting Nerve Root by either a Herniated Disc, Cervical Spondylotic Changes, Cervical Instability, or Congenital Deformity

Adrian P. Jackson, MD  
Cervical Spine Specialist

---

---

---

---

---

---

---

## *Radiculopathy*

- ❑ Majority of Radiculopathies Resolve with Conservative Treatment
- ❑ Surgery is Always a Last Resort Consideration & Ultimately a Quality of Life Decision (not made by surgeon)

Adrian P. Jackson, MD  
Cervical Spine Specialist

---

---

---

---

---

---

---



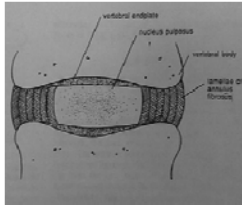

Adrian P. Jackson, MD  
Cervical Spine Specialist

---

---

---

---

---

---

---

---

## *Cervical Disc Herniation*

- Cervical Discs:
  - Smaller Nucleus Pulposus than Lumbar Discs
- Most Cervical Herniations occur Posterolaterally, with Compression and Irritation of the Spinal Nerve




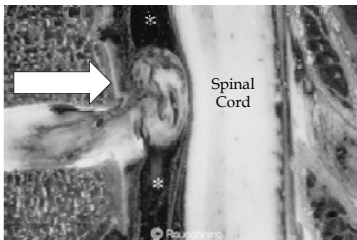

---

---

---

---

---

---

---

---

## Cervical Disc Herniation



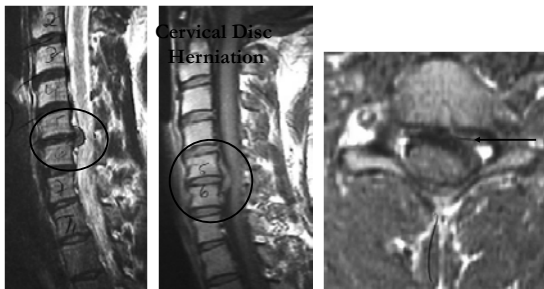

Adrian P. Jackson, MD  
Cervical Spine Specialist

---

---

---

---

---

---

---

---



## Operative vs. Non-operative




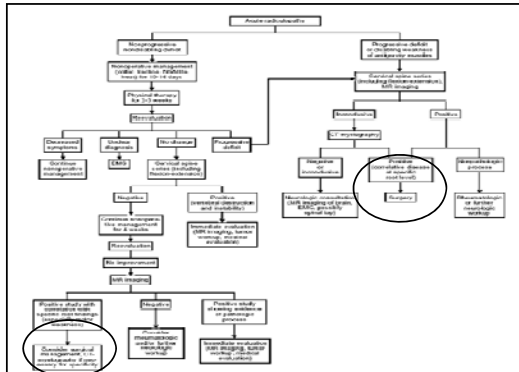

---

---

---

---

---

---

---

---

## Non-Operative Management

- NSAIDs, Antispasmodics, Occasional Narcotics
- Epidural Steroid Injections: Not Completely Benign but Overall Favorable Risk Profile in the Right Hands
- Oral Steroids not Generally Recommended, Unless Injections not Immediately Available

Adrian P. Jackson, MD  
Cervical Spine Specialist

---

---

---

---

---

---

---

---

## Non-Operative Management

- Physical Therapy/Chiropractic - for Strengthening of Paraspinal Muscles, Heat/Cold Therapy, Electrical Stimulation for Spasm
- Cervical Traction -Thought to Relieve Pressure on Nerve Root, Increase Blood Flow and Decrease Ischemia
- Time, Time, Time



Adrian P. Jackson, MD  
Cervical Spine Specialist

---

---

---

---

---

---

---

---

## Operative Management

- Considered if:
  - Progressive Neurologic Deficit
  - Disabling Neurologic Deficit, eg. Severe Weakness or Myelopathy
  - Unresponsive Non-Operative Management for at *Least* 6 Weeks if Possible

Adrian P. Jackson, MD  
Cervical Spine Specialist

---

---

---

---

---

---

---

## Surgical Options



- Anterior Cervical Discectomy and Fusion (ACDF)
- Posterior Lamino-Foraminotomy

Adrian P. Jackson, MD  
Cervical Spine Specialist

---

---

---

---

---

---

---

## ACDF

- First Described by Robinson & Smith (1955)
- Stabilizes Motion Segment, Direct Decompression of Canal and Foramen, Minimized Need for Manipulation of Spinal Cord and/or Nerve Root
- Treatment of Choice for Radiculopathy with Axial Neck Pain, Centrally Located Disease or if There is any Degree of Segmental Kyphosis



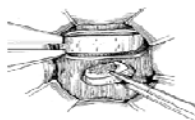

Adrian P. Jackson, MD  
Cervical Spine Specialist

---

---

---

---

---

---

---

## ACDF

- 94% Good/Excellent Outcome for Single Level Pathology with Radiculopathy
- Majority of Cervical Spine Pathology Needs to be Addressed with an Anterior Approach for Safety of the Spinal Cord and for the Best Chance of a Good Clinical Outcome



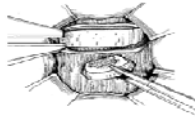

Adrian P. Jackson, MD  
Cervical Spine Specialist

---

---

---

---

---

---

---

---



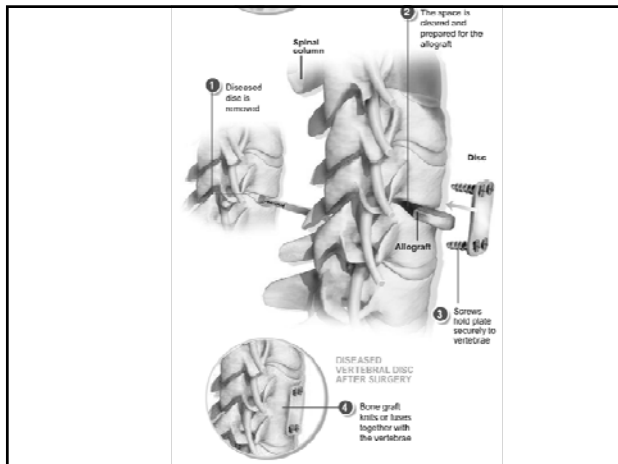

---

---

---

---

---

---

---

---

## ACDF



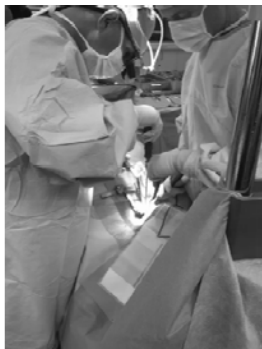

Adrian P. Jackson, MD  
Cervical Spine Specialist

---

---

---

---

---

---

---

---

## Posterior Laminoforaminotomy

- Allows Decompression of Facet Joint and Lamina if Necessary
- 75% Good/Excellent Outcome for Single Level Pathology with Radiculopathy with Appropriate Posterior/Lateral Pathology



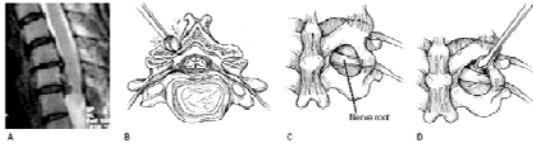

Adrian P. Jackson, MD  
Cervical Spine Specialist

---

---

---

---

---

---

---

---

## Posterior Lamino- Foraminotomy

- Posterior Exposure can be Much More Invasive than Anterior Approach
- Minimally Invasive Exposure Tubes don't Strip the Muscles and are less Invasive



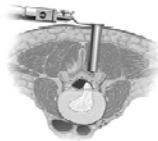

Adrian P. Jackson, MD  
Cervical Spine Specialist

---

---

---

---

---

---

---

---

## Post-op Course

- It is **CRITICAL** to Have a Consistent Post-Op Plan When Managing Work Comp Patients
- Any Post-Op Patient, Work Comp or Otherwise, can have Post-Op Issues and Need to be Evaluated Individually, but some of the other Secondary Gain Issues can be Avoided by a Consistent Plan Outlined Pre-Operatively
- Not the Environment to "Fly by the Seat of Your Pants"

Adrian P. Jackson, MD  
Cervical Spine Specialist

---

---

---

---

---

---

---

---

### *Post-op Course*

- ❑ Maximum of 6 Weeks @ Temp Total Disability
- ❑ 6 Weeks @ Restricted Duties
- ❑ Anticipated Return to Full Duty with No Restrictions @ 3 Months (Based on Radiographs, not Subjective Complaints)
- ❑ Patients are Made Fully Aware of Post-Op Expectations in Writing Prior to Surgery

Adrian P. Jackson, MD  
Cervical Spine Specialist

---

---

---

---

---

---

---

### *How to Plan for Reserves*

- ❑ It is Always a Challenge to Plan Reserves for a Specific Patient
- ❑ Here is an Outline of a Typical Course of 2 of our Most Common Diagnoses
- ❑ These are, of Course, Ideal Circumstances and not Every Patient will Follow this Exactly, but Having a Plan is Critical to Efficient Management

Adrian P. Jackson, MD  
Cervical Spine Specialist

---

---

---

---

---

---

---

### *Cervical Strain*

- ❑ Typically Seen by Occupational Health Initially
- ❑ 2-4 weeks of PT Pursued, Occasionally Repeated, with Light Duty Restrictions
- ❑ If no Improvement, MRI Usually Ordered and the Patient is Referred on to Either a Spine Surgeon or PM&R

Adrian P. Jackson, MD  
Cervical Spine Specialist

---

---

---

---

---

---

---

### *Cervical Strain*

- Additional PT Usually Ordered, 3 Times/Week for a Month
- At that Point Usually Released at MMI, Regardless of Whether They are Asymptomatic
- Majority of Recovery in 2-3 Months Following a Strain, the Rest is Time Dependent and Work Activities are Part of Rehab. Avoid Invasive Treatments

Adrian P. Jackson, MD  
Cervical Spine Specialist

---

---

---

---

---

---

---

### *Cervical Radiculopathy*

- Early Course Usually Consistent with That of a Strain, Although not Unreasonable to Get an Early MRI
- If There are Significant MRI Findings, a Referral to a Surgeon is Usually Made
- Based on Exam; Observation, PT, ESI or Surgery Recommended

Adrian P. Jackson, MD  
Cervical Spine Specialist

---

---

---

---

---

---

---

### *Single Level Radiculopathy*

- PT not Always Effective in Significant Radiculopathy
- ESIs are the Big Gun Symptomatic Treatment, not Usually Long-Term Treatment, but 3 Good Reasons to Try Them:
- Long Term in Small Percentage, Diagnostic in Most & Improve Surgical Outcome

Adrian P. Jackson, MD  
Cervical Spine Specialist

---

---

---

---

---

---

---

### *Single Level Radiculopathy*

- If All Else Fails, and the Patient and Problem are Surgically Fixable, a Surgical Option May Become the Definitive Final Recommendation
- I Will Outline a Routine Patient that Goes Through a Single Level ACDF

Adrian P. Jackson, MD  
Cervical Spine Specialist

---

---

---

---

---

---

---

### *Single Level ACDF*

- 4 Weeks of PT
- MRI (preferably closed)
- ESI times 2
- Single Level ACDF, codes 22551, 22845, 22851, 20936, 76000, Occasionally 63081/63082
- Hospital Codes Based on Surgical Codes

Adrian P. Jackson, MD  
Cervical Spine Specialist

---

---

---

---

---

---

---

### *Post-OP ACDF*

- 6 Weeks on TTD
- 6 Weeks on Restricted Duties
- 21 Post-OP PT Visits
- Probable Return to Ordinary Duties at MMI 3 Months after Surgery
- Unlikely to Have Permanent Restrictions or Require FCE

Adrian P. Jackson, MD  
Cervical Spine Specialist

---

---

---

---

---

---

---

## *A Word on Ratings*

- Ratings Should be Based on the **Symptoms Following the Injury**, not on Subjective Complaints at the Completion of Treatment or even the Treatment Pursued (eg. Surgery)
- See AMA Guides to Impairment 4<sup>th</sup> Edition, Page 100, 2<sup>nd</sup> Paragraph

Adrian P. Jackson, MD  
Cervical Spine Specialist

---

---

---

---

---

---

---

## *Plate Placement Matters*

*First, Do No Harm*



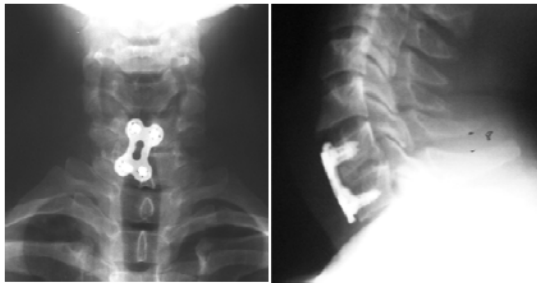

Adrian P. Jackson, MD  
Cervical Spine Specialist

---

---

---

---

---

---

---

## *Under Flexion*



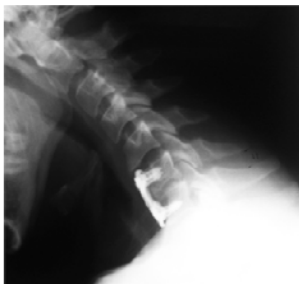

Adrian P. Jackson, MD  
Cervical Spine Specialist

---

---

---

---

---

---

---



### *Do It Right the First Time*

- ❑ Failed Surgery on a Work Comp Patient Resulting in Revision Surgery More than *Quadruples* the Overall Cost of the Claim
- ❑ This Includes Additional Surgical Costs (Higher than the First Procedure), Lost Time from Work, Additional Settlement Costs and a Greater Chance of Disability
- ❑ Even if Costs Appear Higher Initially, it is Always More Cost-Effective to Fix it Once

Adrian P. Jackson, MD  
Cervical Spine Specialist

---

---

---

---

---

---

---

### *Do It Right the First Time*

- ❑ Off Work More than 12 Months from the Time of Injury Dramatically Reduces the Chance of Return to Pre-Injury Work Status
- ❑ The Average Time to Revision for a Failed First Attempt is 2.5 Years
- ❑ Control the Variables that You Can, there will certainly be many that you can't

Adrian P. Jackson, MD  
Cervical Spine Specialist

---

---

---

---

---

---

---



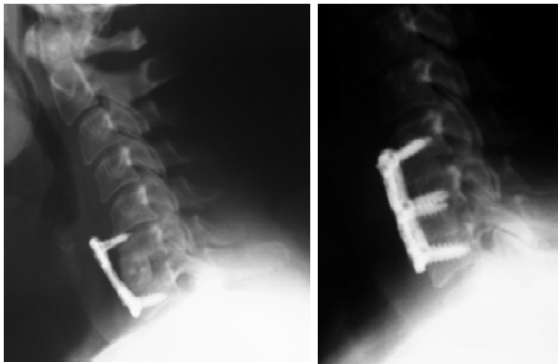

Adrian P. Jackson, MD  
Cervical Spine Specialist

---

---

---

---

---

---

---

*38 yo Nurse*



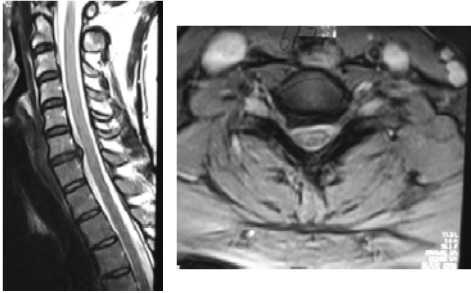

Adrian P. Jackson, MD  
Cervical Spine Specialist

---

---

---

---

---

---

---

---

*@ 3 weeks post-op*



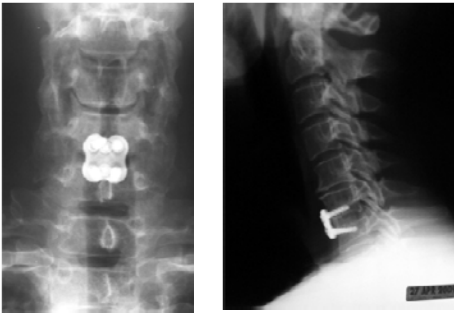

Adrian P. Jackson, MD  
Cervical Spine Specialist

---

---

---

---

---

---

---

---

*52 yo Firefighter  
@ 3 weeks post-op*



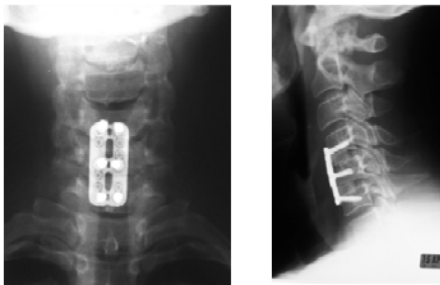

Adrian P. Jackson, MD  
Cervical Spine Specialist

---

---

---

---

---

---

---

---

*38 yo Construction Worker  
@ 3 weeks post-op*



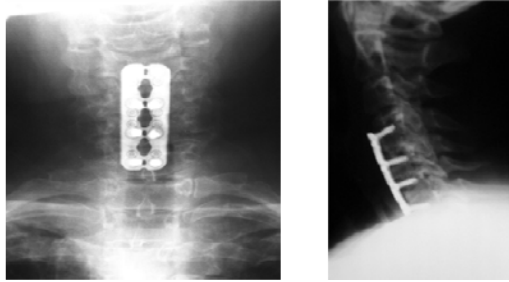

Adrian P. Jackson, MD  
Cervical Spine Specialist

---

---

---

---

---

---

---

---

*43 yo Truck Mechanic*



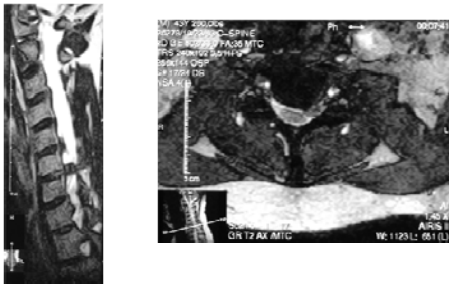

Adrian P. Jackson, MD  
Cervical Spine Specialist

---

---

---

---

---

---

---

---

*ACDF C 5-7*



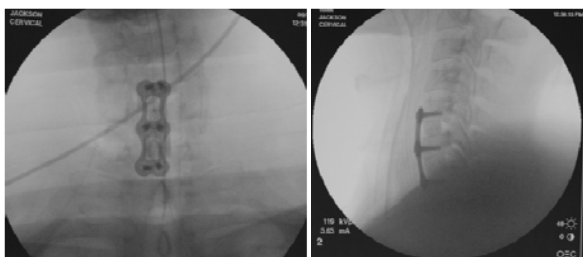

Adrian P. Jackson, MD  
Cervical Spine Specialist

---

---

---

---

---

---

---

---

*44 y.o. Retired Football Player*



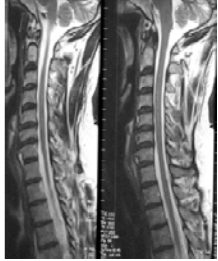

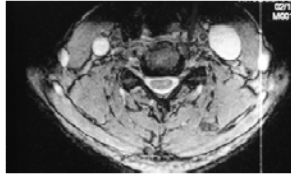

Adrian P. Jackson, MD  
Cervical Spine Specialist

---

---

---

---

---

---

---

---

*@ 3 weeks post-op*



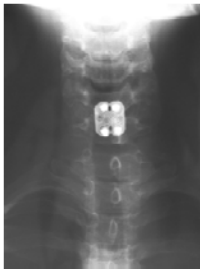

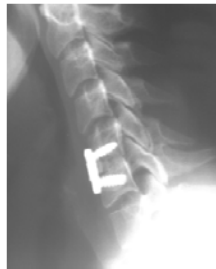

Adrian P. Jackson, MD  
Cervical Spine Specialist

---

---

---

---

---

---

---

---

*36 yo trauma*



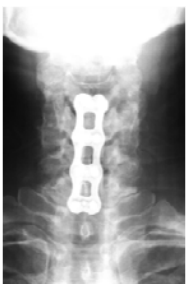

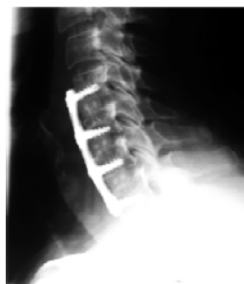

Adrian P. Jackson, MD  
Cervical Spine Specialist

---

---

---

---

---

---

---

---

### *43 yo with myelopathy*



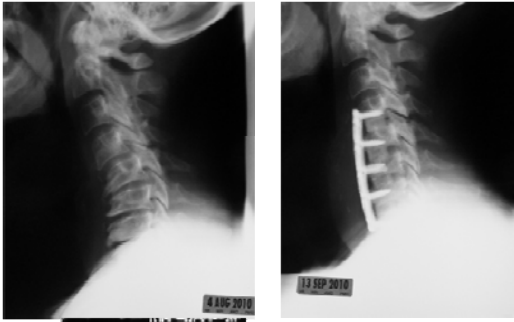

Adrian P. Jackson, MD  
Cervical Spine Specialist

---

---

---

---

---

---

---

---

### *Summary*

- ❑ Disc Degeneration Can Lead to Several Types of Neurologic Dysfunction
- ❑ Differential Diagnosis is Based on Symptoms, Location, and Radiographic Data
- ❑ Most Conditions Can be Managed Conservatively Initially with Good Results

Adrian P. Jackson, MD  
Cervical Spine Specialist

---

---

---

---

---

---

---

---

### *Summary*

- ❑ In Refractory Cases, Surgical Treatment can Provide Excellent Results. Approach Should be Dictated by Predominant Location of the Pathology (Anterior or Posterior)
- ❑ If the Surgeon is Comfortable with all of the Options, the Best Choice for the Patient will be Available

Adrian P. Jackson, MD  
Cervical Spine Specialist

---

---

---

---

---

---

---

---



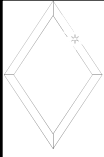

***THE END***



---

---

---

---

---

---

---

---