

Rotator Cuff, Labrum, & Biceps Injuries

38th Annual
Workers Compensation Seminar
October 3, 2012
Jacob S. Stueve MD

Shoulder Injuries in Workers Compensation Population

Kansas

- Department of Labor 2011
- 3,459 shoulder claims
- 23%* upper extremity injuries
- Mean medical \$18,111

Shoulder Injuries in Workers Compensation Population

- 29% of all upper extremity claims
- 54 of 10,000 full time equivalents
- Cost \$10,776 per claim
- Avg 244 lost work days

Silverstein et. al 8 year data from Washington state 1987-95

Workers Comp Injury Claims Rotator Cuff Injury

- 2nd most common reported specific injury



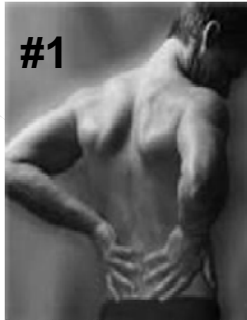

Significant Cost (Specialist Plug)



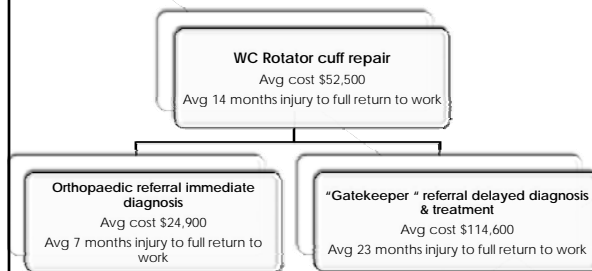

*Savoie et. al. JSES 1996

Clinician Challenge

- Workers Compensation claim is predictor of worse outcome
- Workers comp patients self assessed function/pain worse than matched non-workers comp patients
- Workers comp patients have lower expectations



Brief Outline

- Rotator Cuff Tears
- Labral Tears
- Proximal Biceps Injury



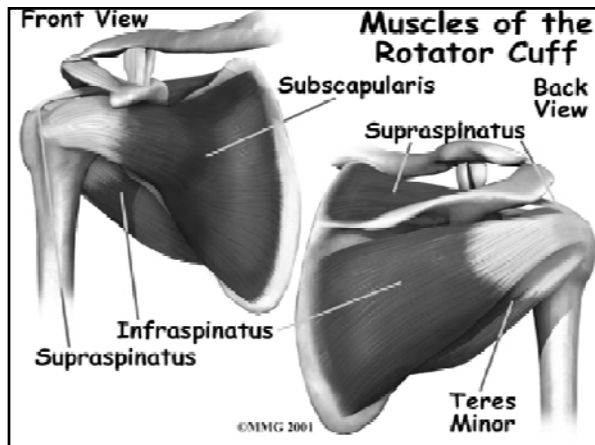

Anatomy & Biomechanics



- › Supraspinatus- initiates humeral abduction
- › Infraspinatus- humeral external rotation
- › Teres Minor- humeral external rotation
- › Subscapularis- humeral internal rotation and humeral head depression



Anatomy & Biomechanics

● Dynamic Stability

- › Compresses humeral head in glenoid to provide a fulcrum for active motion
- › Resists shear of deltoid abduction
- › Mechanical block to dislocation



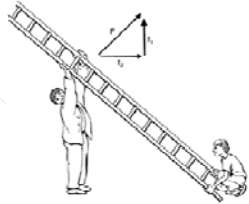

Diagnosis

● Exam

- › Strength Testing
 - Supraspinatus
 - Jobe's test pain and weakness
 - Subscapularis
 - Belly press & lift off
 - Infrapinatus
 - External rotation weakness/lag sign
 - Teres minor
 - Hornblowers



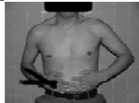

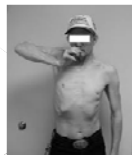

Diagnosis

● Imaging

- › MRI
 - Most useful
 - Tear partial vs. full
 - Atrophy/Fatty Infiltrate
 - Retraction
 - Concomitant pathology
- › Dynamic Ultrasound
 - pacemaker/shoulder replacement
- › CT arthrogram



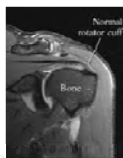

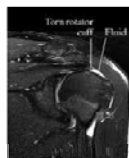

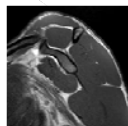

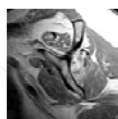

Partial versus Full thickness tears

- Partial thickness tear also partially intact
 - Better prognosis
 - Most do not need repair
- Full thickness tear
 - Will progress (enlarge)
 - Muscle atrophy/fatty degeneration
 - Poorer function



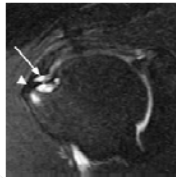

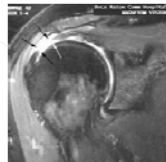

Non-operative Management

Partial tears

- Physical therapy
 - Phase I- symptom control
 - Phase II- stretch
 - Phase III- strengthen
 - Scapular stabilizers progressing to provocative RTC strengthening
 - Phase IV- return to activity



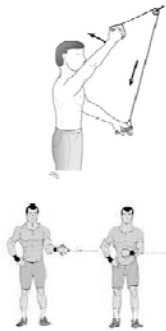

Operative repair

- Early Operative Intervention Likely Leads to Improved Outcomes
 - Schaefer et al (CORR 2002); Repaired Isolated Supraspinatus Tears → Improvement in Strength Correlated with Muscle Belly Degeneration
 - Harryman et al (JBJS 1991); Functional outcome of repair closely correlated with size of re-tear defect determined by ultrasound. Large tears without re-tear had same outcomes as small tears



Open versus Arthroscopic

<ul style="list-style-type: none"> Open repair (Gold Standard) <ul style="list-style-type: none"> Stronger fixation <ul style="list-style-type: none"> Newer studies question Risk deltoid dehiscence 	<ul style="list-style-type: none"> Arthroscopic <ul style="list-style-type: none"> Evaluate & treat other injuries Do NOT need to take down deltoid Less pain??? Faster recovery??? Fixation strength
---	--

Complications

- Re-tear/Failure to heal
 - 20%
 - Many asymptomatic
- Stiffness
 - Arthroscopic release and manipulation
- Infection
 - <1% usually *Propionibacter* *acnes*

Post operative rehab

- About as many protocols as surgeons
- My protocol
 - › 6 weeks sling with abductor pillow; initiate pendulums after week 2
 - Check every 2 weeks if too still start passive stretching
 - › After 6 weeks sling off start stretching and scapular strengthening
 - › Initiate RTC strengthening once motion near normal usually week 9-10
- Mounting evidence better healing rates with minimal movement and strain for first 6 weeks

Workers Comp Outcomes

- Multiple studies report poorer outcomes in workers compensation patients
 - › Watson & Sonnabend JBJS'02 reported pain worse
 - › Henn et.al. JBJS'08 workers comp claim independent variable for worse outcome
 - Secondary variables: secondary gain, psychosocial issues, work demands, comorbidities, smoking
 - › Holtby et. al. JSES'10 workers comp do worse but at least they are much better than if not repaired

Workers Comp Outcomes

- Cuff & Pupello JSES'12
 - › Non-compliance of workers comp patients correlated with worse outcomes
 - WC 52% noncompliance
 - Non-WC 4% noncompliance
 - › Within WC population compliant patients had better outcomes

	WC Compliant	WC Non-compliant
ASES score*	73.1	48.4
SST score^	7.9	4.3
Healing rate	75%	59%

*ASES American Shoulder & Elbow Society; ^SST simple shoulder test

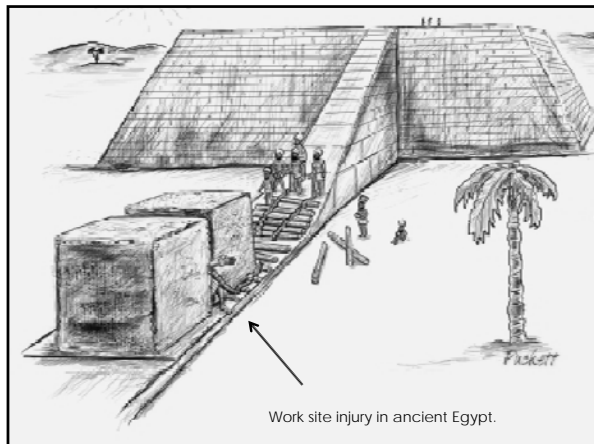

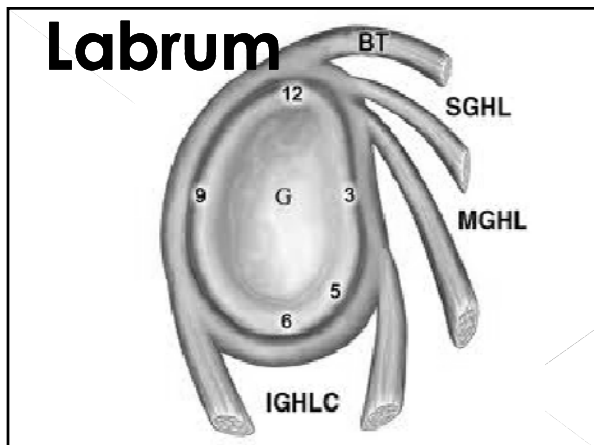

Labral Tears

- Bankart (anterior inferior)
- Posterior
- SLAP (superior labrum anterior posterior)

Bankart tear (anterior inferior labrum)



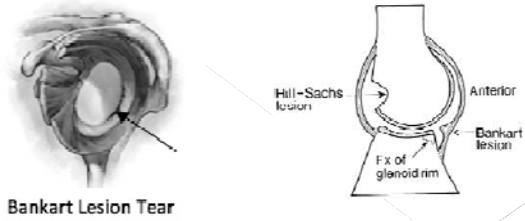

Laxity vs. Instability

Laxity
Increased glenohumeral excursion without perceived dysfunction

Instability
A pathologic condition secondary to increased joint excursion



Mechanism of Injury

- Forced Abduction/External Rotation



Anatomy and Biomechanics

- Static
 - › Glenohumeral congruity
 - › Labrum
 - › Glenohumeral ligaments
 - › Negative pressure
- Dynamic
 - › Scapulohumeral rhythm
 - › Rotator cuff
 - › Joint compression
 - › Biceps tendon

Age Matters

- >20
 - › 90+% recurrence
- 20-40
 - › 35-74% recurrence
- >40
 - › 10% recurrence
 - › High rate RTC tear



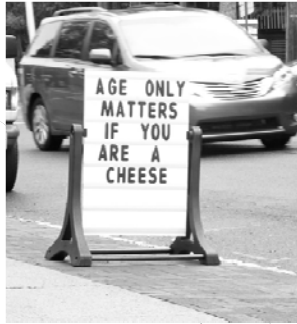

Evaluation

- Exam
 - › Neuro status
 - › Direction of instability
 - › Apprehension
 - › Rotator cuff
- Radiologic
 - › X-ray-axillary view
 - › CT-best for fracture
 - › MRI arthrogram



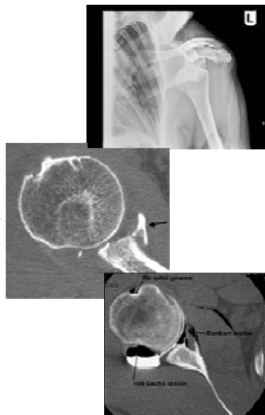

Management

● Non-operative

- › Sling- not shown to prevent recurrence
- › Therapy- strengthen dynamic stabilizers and restore scapulo-thoracic rhythm



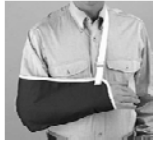

Management

● Operative

- › Bankart repair
 - Open
 - Anatomic repair
 - Subscapularis takedown
 - INCREASED STIFFNESS
 - Arthroscopic
 - Preserve subscapularis
 - Recurrence rates approaching open results



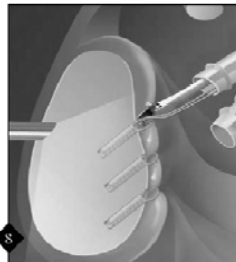

Bone deficiencies

● Hill-Sachs

- › Engaging lesions
- › Defect graft; Remplissage; glenoid grafting



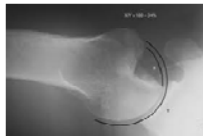

● Glenoid bone loss

- › >20% must address
- › Repair fractures
- › Bone graft- coracoid vs iliac crest



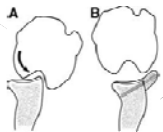

Post-operative rehab

- Similar to rotator cuff
- 6 weeks sling immobilization and pendulums at 2 weeks
- Begin stretching at 6 weeks (avoid passive and manual if possible)
- Strengthening once motion returned; will not release full prior to 5 months

Workers Comp Outcomes

- Hattey et. al. JSES'01
 - > Higher rate of recurrence of instability and full functional outcome

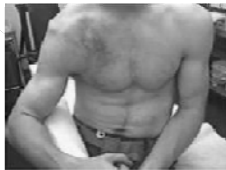

Labral Tears

- Bankart (anterior inferior)
- Posterior
- SLAP (superior labrum anterior posterior)

Posterior labral tear



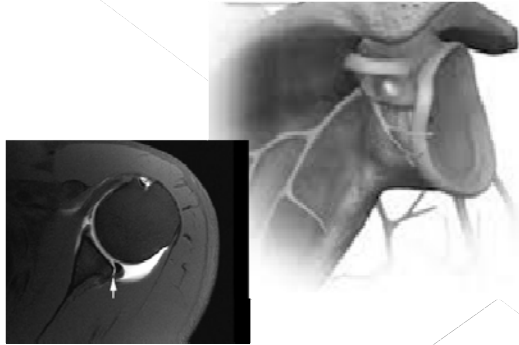

Posterior Instability

- Acute posterior dislocation
 - › Electrocutation
 - › Often missed- extreme lack of external rotation
- Treatment
 - › Reduction
 - › Gunslinger brace



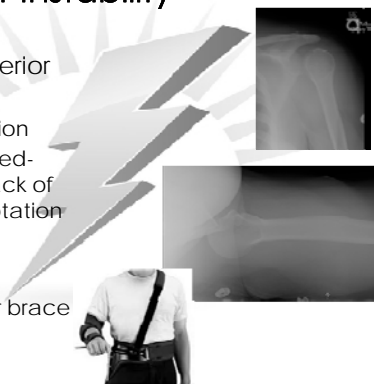

Recurrent Posterior Instability

- Rarely a discrete injury
 - <25% report injury
- Often due to repetitive microtrauma from axial loads in adducted arm in internal rotation



Soft Tissue/Bone Issues

- Posterior labral tear (reverse Bankart)
- Posterior capsule insufficiency
- Rotator interval insufficiency
- Posterior glenoid bone loss
- Reverse Hill-Sachs
- Glenoid/Humeral Retroversion

Management

- Non-operative
 - Sling- not shown to prevent recurrence
 - Therapy- strengthen dynamic stabilizers and restore scapulo-thoracic rhythm



Surgical Repair

- Anatomic labral repair
- Posterior capsular plication
- Rotator interval closure



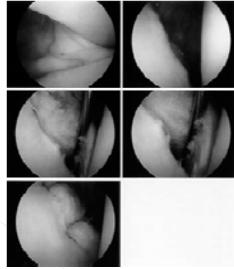

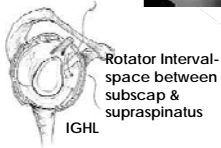

Post-operative Rehab

- Same as Bankart
- 6 weeks sling immobilization (*possible gunslinger*) and pendulums at 2 weeks
- Begin stretching at 6 weeks (avoid passive and manual if possible, *and sometimes internal rotation stretch*)
- Strengthening once motion returned; will not release full prior to 5 months



Labral Tears

- Bankart (anterior inferior)
- Posterior
- SLAP (superior labrum anterior posterior)

Superior Labrum Anterior Posterior tear



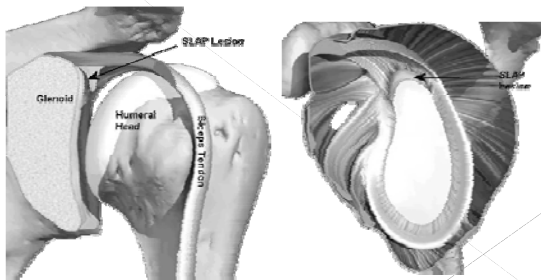

Anatomy

- Biceps attachment to supraglenoid tubercle
 - 5 mm medial to superior rim of glenoid
 - Hyaline cartilage leading to tubercle



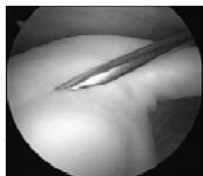

Anatomy

- Many anatomic variants of superior labrum (13 to 25%)
 - Rao (2003), Ilahi (2002)
- “Buford” complex
 - Williams (1994)
 - Bents (2005) 83% correlation with SLAP tear
- Sublabral hole
- Meniscoid labrum
 - Davidson (2004)



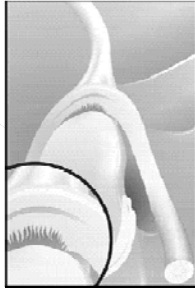

Classification

- Type I
 - > 11% Fraying
- Type II
 - > 41% Detachment of biceps anchor
- Type III
 - > 33% Bucket handle tear w/o extension to biceps
- Type IV
 - > 15% Type III with extension into biceps



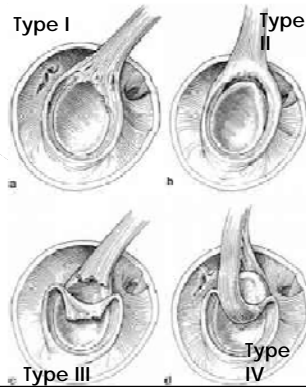

SLAP Pathophysiology Theories

- Usually a traumatic event
- Compression
 - Fall onto an abducted upper extremity
- Traction
 - Avulsion of superior labrum with traction and biceps contraction
- “Peel-back”
 - Abduction and external rotation: shear force on superior labrum



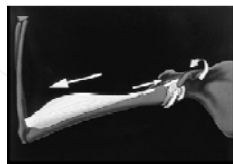

SLAP Pathophysiology Theories

- Failure of LHB function

- Subtle shoulder instability leads to biceps overload with failure at the biceps anchor??



- Repetitive injury to the biceps anchor leads to functional incompetence and secondary capsular overload??

Clinical Assessment Analysis

- Clinical Assessment Meta-analysis, Jones (2007)
 - No one test is superior
 - Original study always had "best" results
 - High variability between independent evaluations of SLAP-specific tests

Study	Sensitivity (%)	Specificity (%)	PPV (%)	NPV (%)
O'Brien et al ^{18*}	100	56.6	54.6	100
Parentis et al ¹⁹	62.5	50	35.5	75.4
McFarland et al ²⁰	47	55	10	91
Stroem et al ²¹	54	31	34	50
Gruchis and Jones ²	63	73	87	40
Myers et al ¹⁴	77.6	11.1	70	14.3
Valasek et al ²²	54	60	52	62

NPV = negative predictive value; PPV = positive predictive value

*Study involving SLAP-specific test

"Physical exam cannot be used as the sole basis of a diagnosis of a SLAP lesion"

Imaging

- MRI, Bencardino (2000)
- Correlated MRI findings with arthroscopic findings prospectively in 159 patients
- MRI arthrogram:
 - Sensitivity 89%
 - Specificity 91%
 - Accuracy 90%



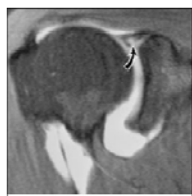

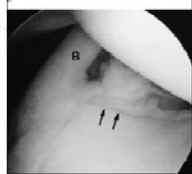

Management

- Non-operative

- › Sling- not shown to prevent recurrence
- › Therapy- strengthen dynamic stabilizers and restore scapulo-thoracic rhythm







Surgical Management

- Type I debridement
- Type II repair
- Type III debridement
- Type IV repair
- Biceps tenotomy vs tenodesis



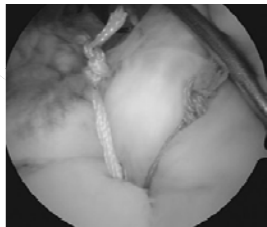

Post-operative Rehab

- Similar to rotator cuff (if cuff repaired concomitantly need to watch for stiffness)
- 6 weeks sling immobilization and pendulums at 2 weeks
- Begin stretching at 6 weeks (avoid passive and manual if possible)
- Strengthening once motion returned; will not release full prior to 5 months

Outcomes

● More of the same

- Park & Glousman AJSM'11
 - Return to work WC 57.5%/NWC 96.7%
- Verma et. al. JHSS'07
 - WC 42% return to work at previous level
 - 24% re-operation rate
 - Possible traction mechanism vs repetitive use to blame for result discrepancy when compared to athletes



Versus







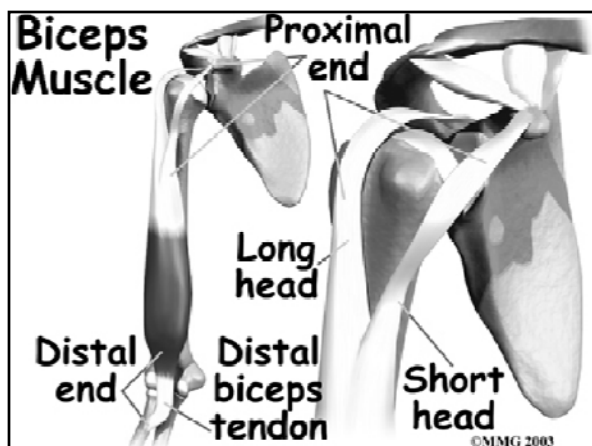

Long head of Biceps

Classic teaching shoulder stabiliser and humeral head depressor

90% cadaver studies

> resists torsion abd/ER

> minimises GH stresses

> reduces translational forces

• Later EMG studies

> low electrical activity throughout ROM

• Bristle MA?

Proximal Biceps Rupture

• Most tolerate very well with no discernible functional loss

> Usually 10% flexion & 20% supination

• Cosmetic deformity

• Non-operative low demand older

• Biceps tenodesis-younger high demand



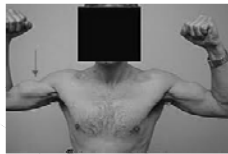

Tenodesis

• No consensus on best technique

> Soft tissue (Pittsburgh)

> Bicipital groove

> Sub pec



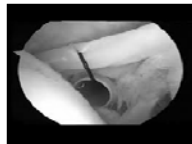

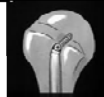

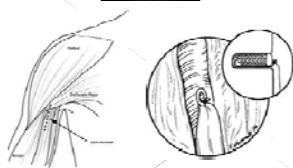

Conclusions

- Soft tissue shoulder injuries are a significant problem in workers comp population
- Workers compensation patients remain challenging despite improvements in diagnosis and treatment